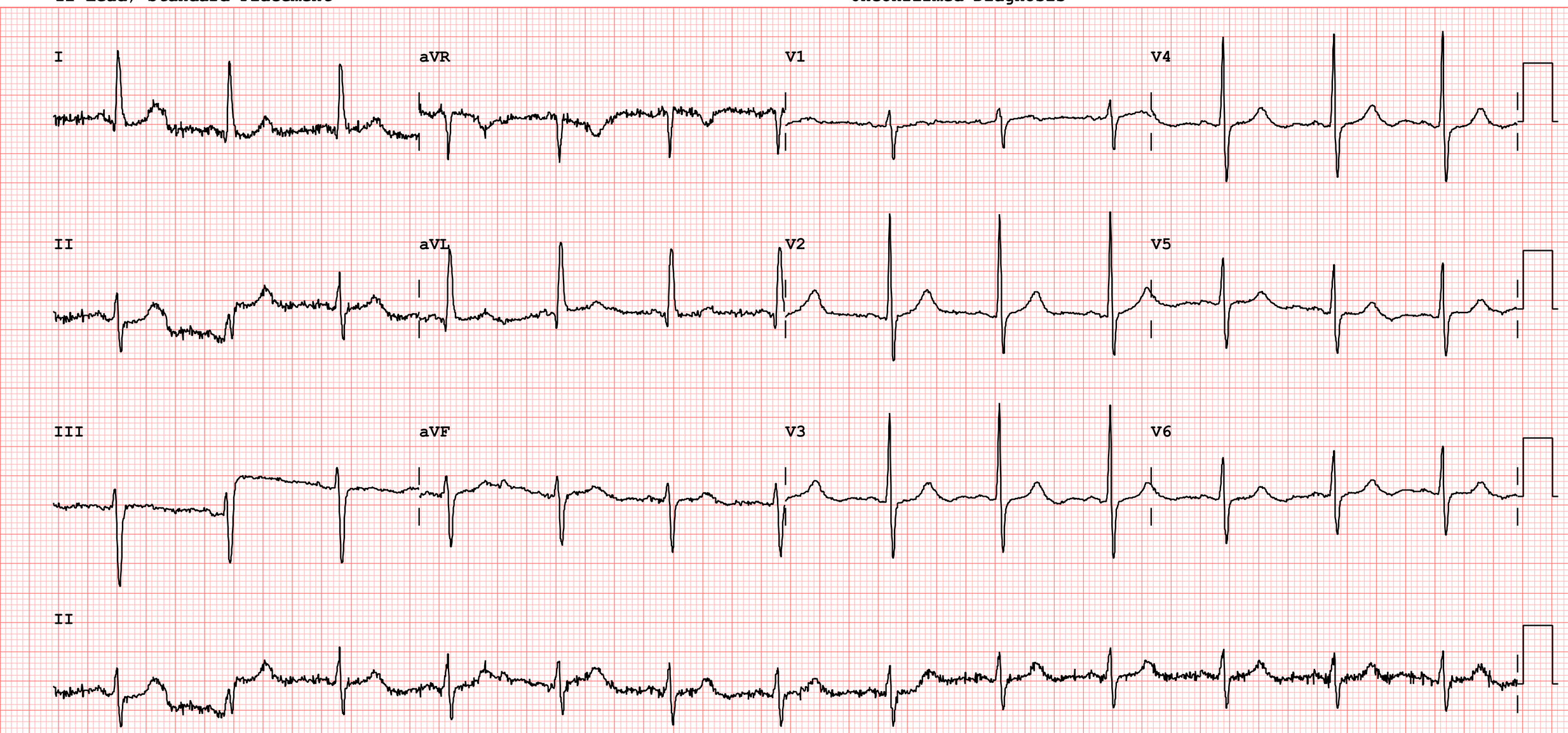
YADHA LAXMINARSAMMA 22/10/2020 16:37:55

70 Years Female SRINIVASA HEART CENTRE,HNK,WGL.

Rate	80	. SINUS RHYTHM	normal P axis, V-rate 50- 99
RR	750	. ABNORMAL R-WAVE PROGRESSION, EARLY TRANSITION	QRS area>0 in V2
PR	140	. LEFT VENTRICULAR HYPERTROPHY	multiple voltage criteria
QRSD	97		
QT	415		
QTcB	479		
QTcF	457		
--AXIS--			
P	-15		
QRS	-29		
T	34		

- ABNORMAL ECG -

12 Lead; Standard Placement Unconfirmed Diagnosis



Device: Speed: 25 mm/sec Limb: 10 mm/mV Chest: 10.0 mm/mV F 60~ 0.15-150 Hz 100B CL P?